EDUCATE - ENGAGE - ENCOURAGE

FROM THE DESK OF GARY VAUGHN, CDT, CTO - PACIFIC AESTHETIC LABORATORY GROUP



PAC TEC

FIX MOMMA'S MOUTH



What is the most common response when people are asked: "What is the first thing you notice when you meet someone?" It probably does not come as a big surprise that surveys show the answer most often given is a person's smile. The smile is an important psychological component of their self-Dr. Thomas Dudney worth and an unattractive smile can

negatively influence how people feel about themselves. As dentists and their teams are well aware, the ability to give someone a beautiful smile is one of the most rewarding things they can do both emotionally and financially. In many cases the dental team is able to greatly improve a patient's self-confidence and self-esteem and in dire situations can have a profound effect that may result in a life changing experience. To be able to achieve the desired results in smile design cases when utilizing indirect restorations, it is important that the dentist has the proper training and expertise as well as a good working relationship with the dental laboratory. The smile design case presented in this article was challenging for a number of reasons. The patient was the winner of a contest called "Fix Momma's Mouth" which our office has participated in for several years with a local radio show. The idea of the contest is for family members to submit a letter with pictures explaining why their mother should win a smile makeover for Mother's day. The contest is designed to attract letters from listeners whose mother is embarrassed by the appearance of their smile and is unable to pay for the necessary treatment. Our office will then pick three finalists which are sent to the radio station where the pictures and letters are put on their website so listeners can vote to determine the winner

who is then announced on the Monday after Mother's Day. With only the submitted pictures to go on when choosing the three finalists and with no x-rays or clinical exam beforehand,



we can sometimes encounter some surprises when we eventually see the contest winner, but must nevertheless treat whatever clinical condition exists. At the initial visit for this year's winner we discovered after radiographs and a clinical exam that the patient/ contest winner had only 8 maxillary teeth (#'s 3, 6, 7, 8, 9, 10, 11 & 14), all with extensive decay, and a lower denture (Fig. 1-4). The patient said she had always had bad

teeth and without the ability to pay for treatment, they had continued to get worse. She also said she was embarrassed by the appearance of her teeth and never smiled. Since it was not possible to do implants, two treatment plans were considered for restoring her smile: 1. build-ups and crowns on the maxillary teeth with a removable partial denture and 2. fixed bridges on teeth #'s 3-7 and 10-14 and crowns on teeth #'s 8 and 9. In an effort to avoid a removable appliance if possible, the latter treatment plan was chosen.

At the next appointment, all of the decay was removed from the 8 maxillary teeth and they were built up to ideal size. shape, and occlusion with a flowable composite (Beautifil

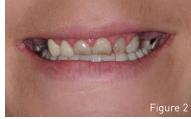

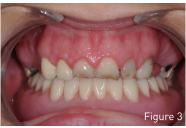

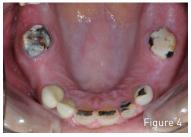

Flow Plus, Shofu). Additionally, indirect pulp caps (Theracal LC, Bisco) were placed in all the teeth with deep decay. Next, a sculptable composite was used to mock-up teeth to simulate pontics #'s 4, 5, 12 & 13 and then an impression was taken of the entire mock-up (#'s 3-14) and set aside to serve as a matrix for fabricating the provisionals. An occlusal bite was also taken and set aside, then the teeth were prepped, first the left side followed by relining the bite and then the right side again relining the bite in order to obtain an accurate occlusal record for mounting the models and to maintain the vertical dimension established by the mock-up. The following was forwarded to the laboratory; a full-arch maxillary impression, an impression of the opposing arch, the relined occlusal record, a face bow, stick bite, impression of the provisionals, pictures, and a written Rx detailing the goals of treatment, length of centrals, shade, and requesting layered zirconia bridges #'s 3-7 and 10-14 and layered zirconia crowns #'s 8 & 9. When the patient returned for the seat appointment the temporaries were removed and the definitive restorations were first tried in and then cemented with a bioceramic luting cement (Ceramir C & B, Doxa). Because of the excellent work of the laboratory, the fit was ideal and very little if any occlusal adjustment was necessary.

As stated at the beginning of this article, smile design cases can be very rewarding because of the positive emotional impact they have on our patient's lives and the sense of accomplishment felt by the entire dental team. Furthermore,

FIX MOMMA'S MOUTH

continued from page 1

due to the number of teeth that often must be restored in order to achieve successful results, these cases can also be very financially rewarding. However, there is something extremely rewarding about providing this type of work for those less fortunate who might not be able to afford treatment and have to go through life embarrassed or ashamed to smile. Dentists



and their teams across the country through many worthwhile programs or simply on their own have been able to experience a great sense of satisfaction by donating their time and expertise.

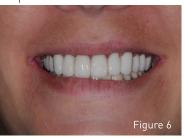

This case would not have been possible without the efforts of Gary Vaughn and his entire team at Corr Dental Lab who donated their time and talents so that this patient might be able to feel confident and enjoy smiling again. A big thank you to Gary and his team for a job well done under less than ideal conditions. (Fig. 5-8)

If you have questions about my article or if you would like to send a case, please contact the Pacific Aesthetic Laboratory Group at www.

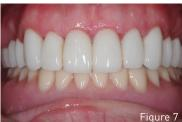

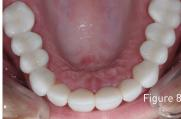

pacificaestheticdentalstudio.com, Gary Vaughn, CDT, CTO (916) 786-6740, or via email gvaughn@thePAC.org.

WHAT'S HAPPENING NOW: THE PACIFIC AESTHETIC CONTINUUM

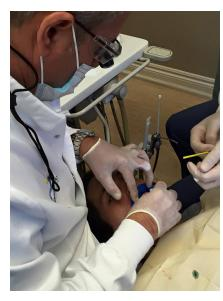

This month we are celebrating our 25th issue of the PAC TEC newsletter. For just over two years the PAC TEC newsletter has been bringing you a monthly look at cases focusing on comprehensive restorative dentistry finished aesthetically.

The Pacific Aesthetic Continuum was founded on these very principles. The regional education program is taught by leading dental professionals including

Dr. Michael Miyasaki, Dr. Thomas Dudney, and Dr. Jack Griffin Starting with one day lectures focusing on the PAC philosophy, aesthetics in your practice, modern materials, occlusion principals, to our Live Patient Hands on Training for doctors from Level I to Level V along with a Full Mouth component taught by Dr. Michael Miyasaki, the PAC's programs are designed to provide you and your team with an entirely new outlook on dentistry and deliver you the information and practical skills needed to apply it in your practice on Monday morning.

This year's San Francisco program brings Dr. Miyasaki to our podium, hosted and assisted by Dr. Samir Ayoub and Dr. Todd Franklin. The dates are September 16-17 and October 14-15. Understanding how to complete a full mouth case with confidence through a systematic approach is invaluable to your skill set. Understanding the fundamentals of case diagnosis, material selection, preparation design, temporization and bonding is now part of every current restorative modality and your patients expect it. In this weekend, each of these programs will run side by side.

Additionally we are pleased to bring you an Over the Shoulder Live Patient program taught by Dr. Thomas Dudney in Southern California. During this demonstration with an optional live patient presentation on day two, Dr. Dudney will discuss the application of sound restorative principles and illustrate their uses during his demonstration with a live patient on day two. Included in this seminar will be the importance of composite mock-ups, preparation design, material selections, provisional restorations, laboratory communication and a multidisciplinary team approach.

And finally coming later this fall to the PAC calendar will be an all new Typodont program preparing doctors to enter the Live Patient Hands-on Program.

To register for a program or for more information please visit www.thePAC.org.

All of these programs are supported by the PACs unique scholarship program designed to help doctors manage the high cost of attending collegiate level continuing education focused on Live-Patient Hands on training and to bring world class education to a regional level. For more information on PAC Scholarships, please visit http://thepac.org/scholarships/. If you have questions about this article or if you would like to send a case, please contact the Pacific Aesthetic Laboratory Group at www.pacificaestheticdentalstudio.com, Gary Vaughn, CDT, CTO (916) 786-6740, or via email gvaughn@thePAC.org.